Tracheoesophageal Fistula-A Manifestation of Esophageal Cancer

Nathan Claydon¹

¹Department of Medicine, University of Tennessee College of Medicine at Chattanooga, Chattanooga, Tennessee, USA

A 78-year old male with a past medical history of treated tuberculosis, tobacco abuse (greater than 75 pack-years), and alcohol abuse, presented with complaints of hemoptysis and odynophagia. His vital signs were normal. Lab work was within normal limits except for haemoglobin of 6.9 mg/dL, international normalized ratio of 1.27, and pre-albumin <3 mg/dL. Physical examination revealed severe cachexia, diffuse wheezing and rhonchi on auscultation, most pronounced in the right middle and lower lung fields. A CT scan

(images below) showed the presence of a tracheoesophageal fistula. He underwent an esophagogastroduodenoscopy, during which biopsies of the proximal and mid-esophagus were obtained. Pathology revealed invasive, moderately differentiated, keratinizing squamous cell carcinoma. An esophageal metal stent was placed for palliation and patient was discharged under hospice care.

Figure 1: Tracheoesophageal fistula as shown by arrows on CT scan images

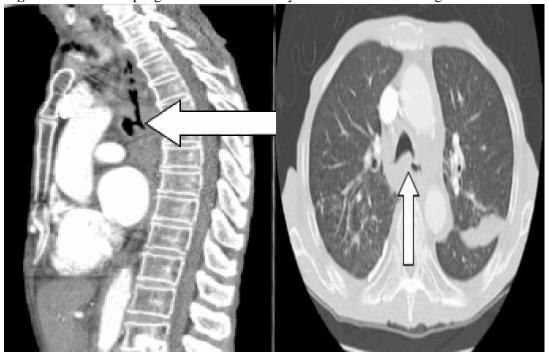

Conflict of Interest: None declared

This article has been peer reviewed.

Article Submitted on: 1st January 2015

Article Accepted on: 18th April 2015

Funding Sources: None declared

Correspondence to: Dr Nathan Claydon

Address: Department of Medicine, University of Tennessee College of Medicine at Chattanooga, Chattanooga, Tennessee, USA

E-mail: nathanclaydon@gmail.co m

Cite this Article: Claydon N. Tracheoesophageal fistula- a manifestation of esophageal cancer. J Pioneer Med Sci 2016; 6 (1): 10